Membre supérieur bras/coude/avt bras (1)



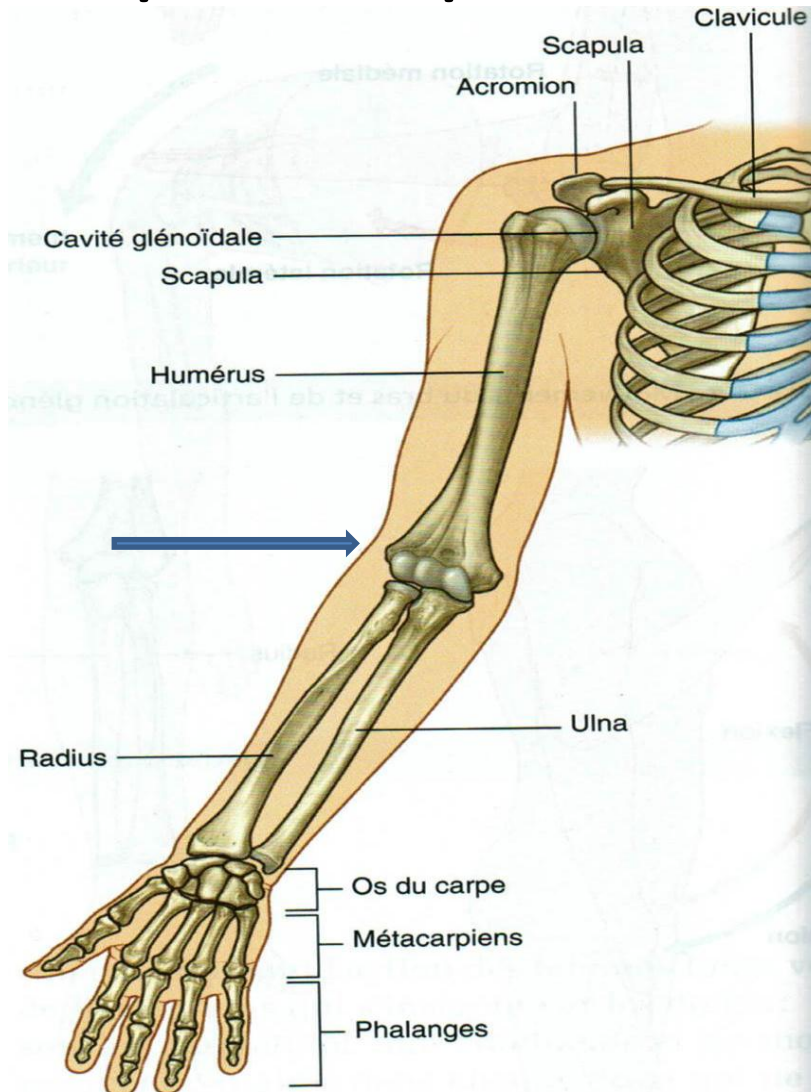

Ostéologie humérus



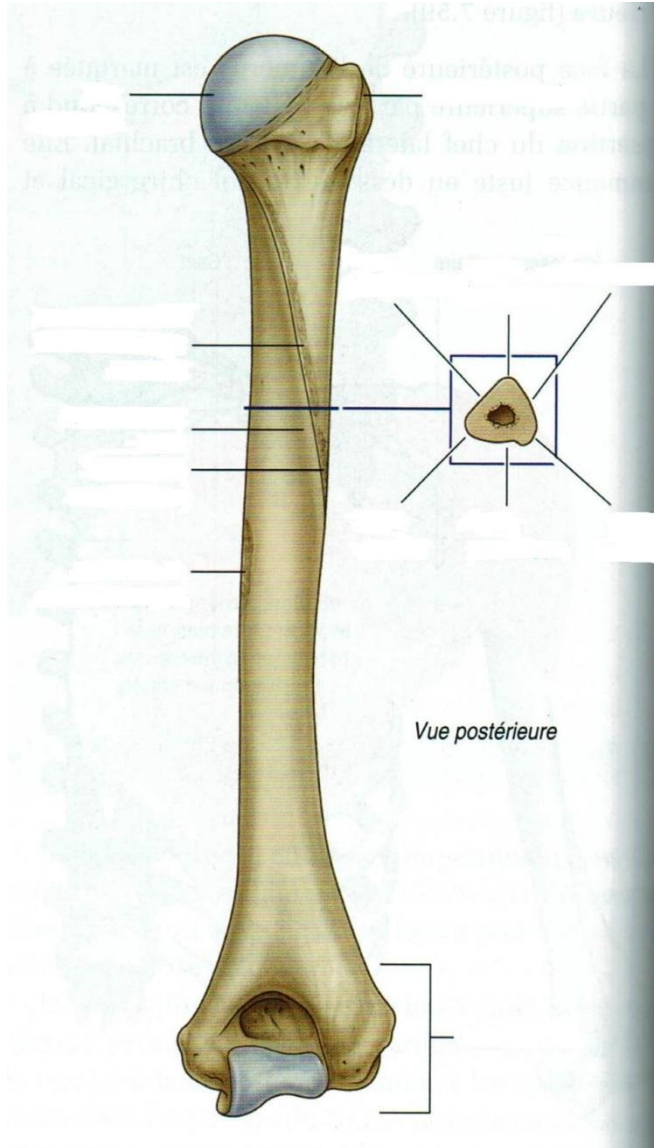

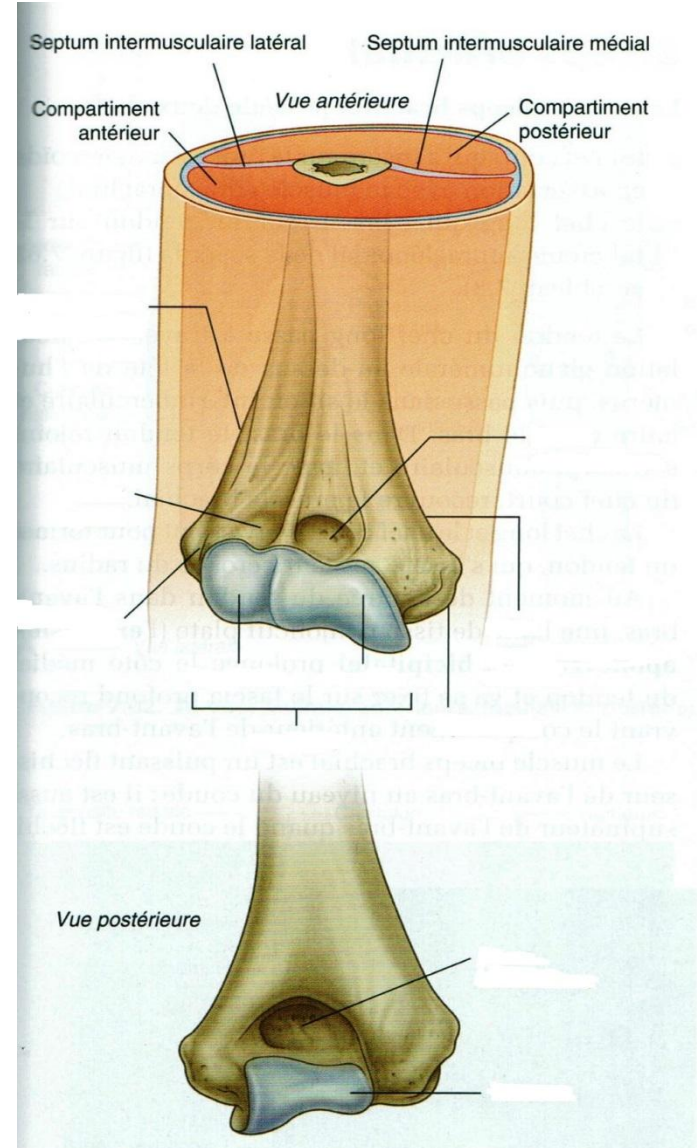

Ostéologie radius



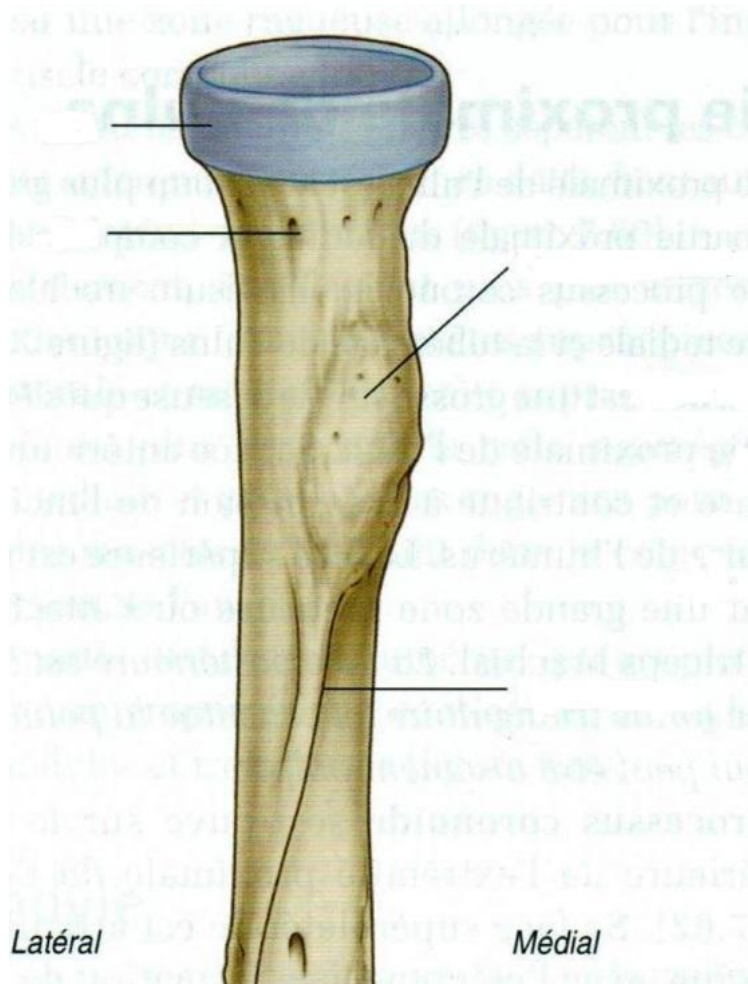

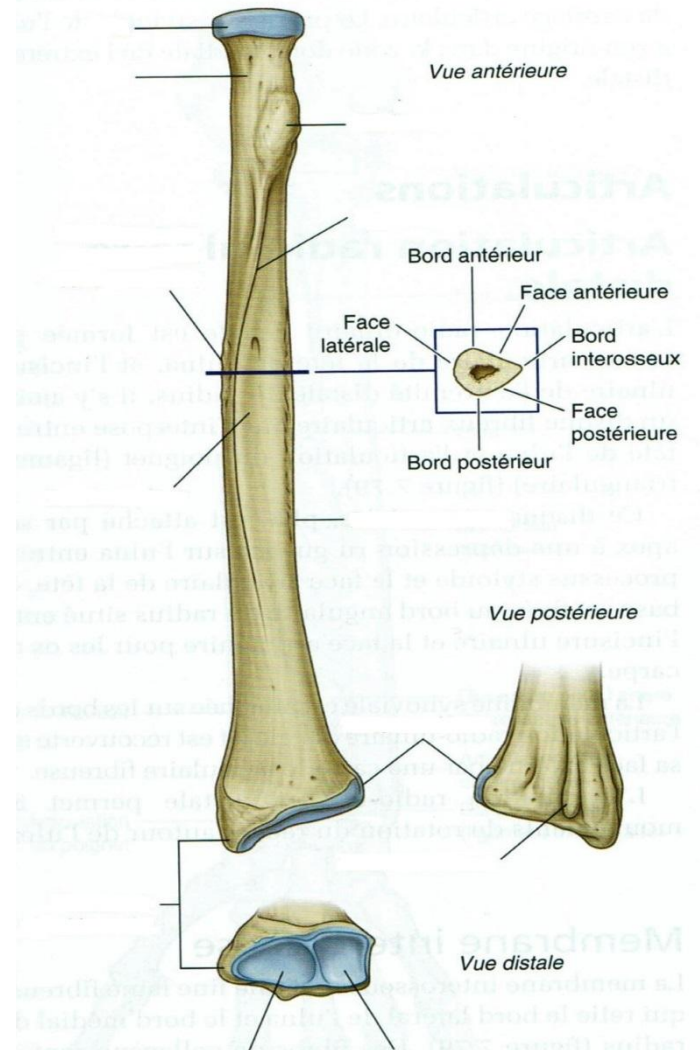

Ostéologie ulna



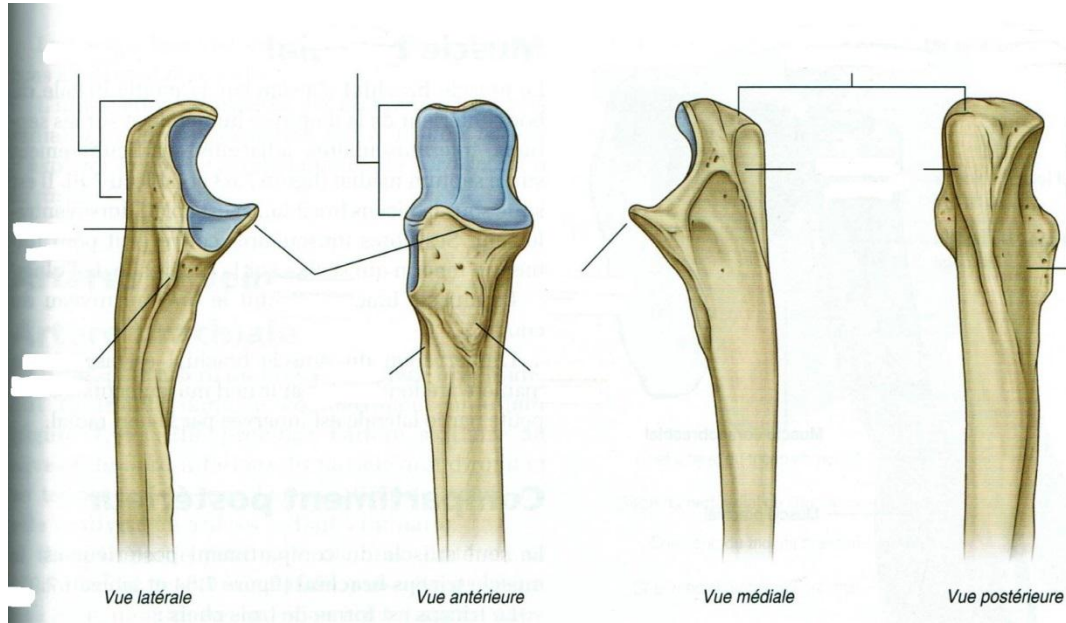

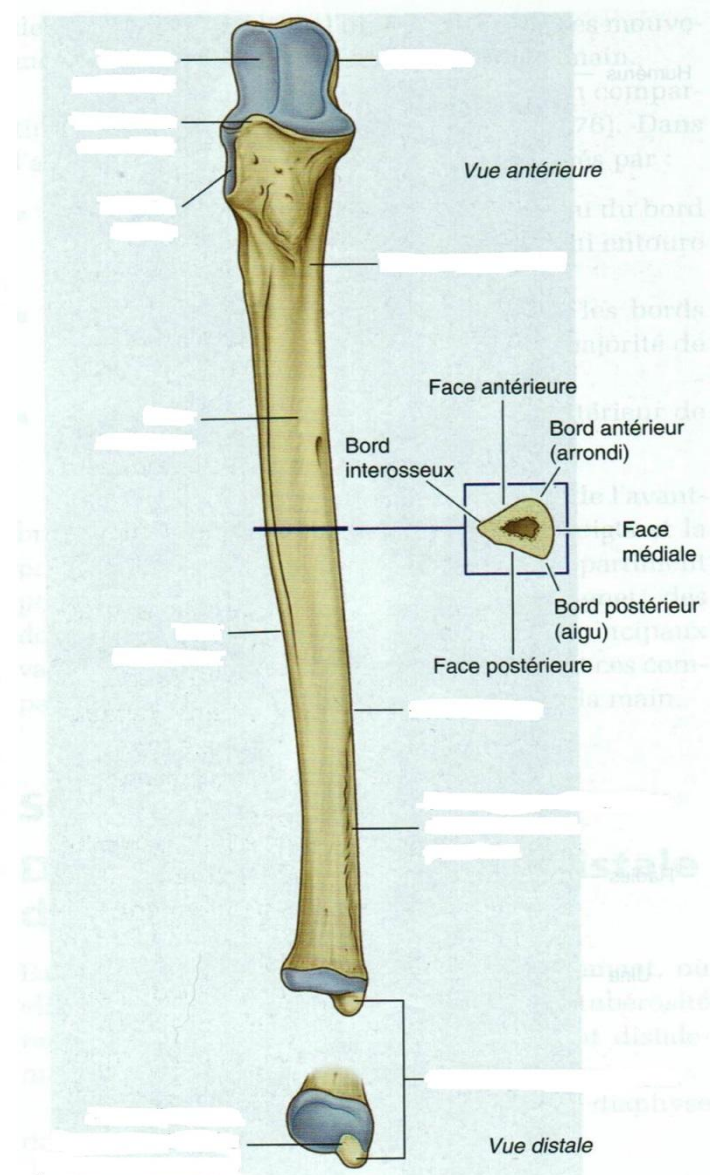

Arthrologie coude

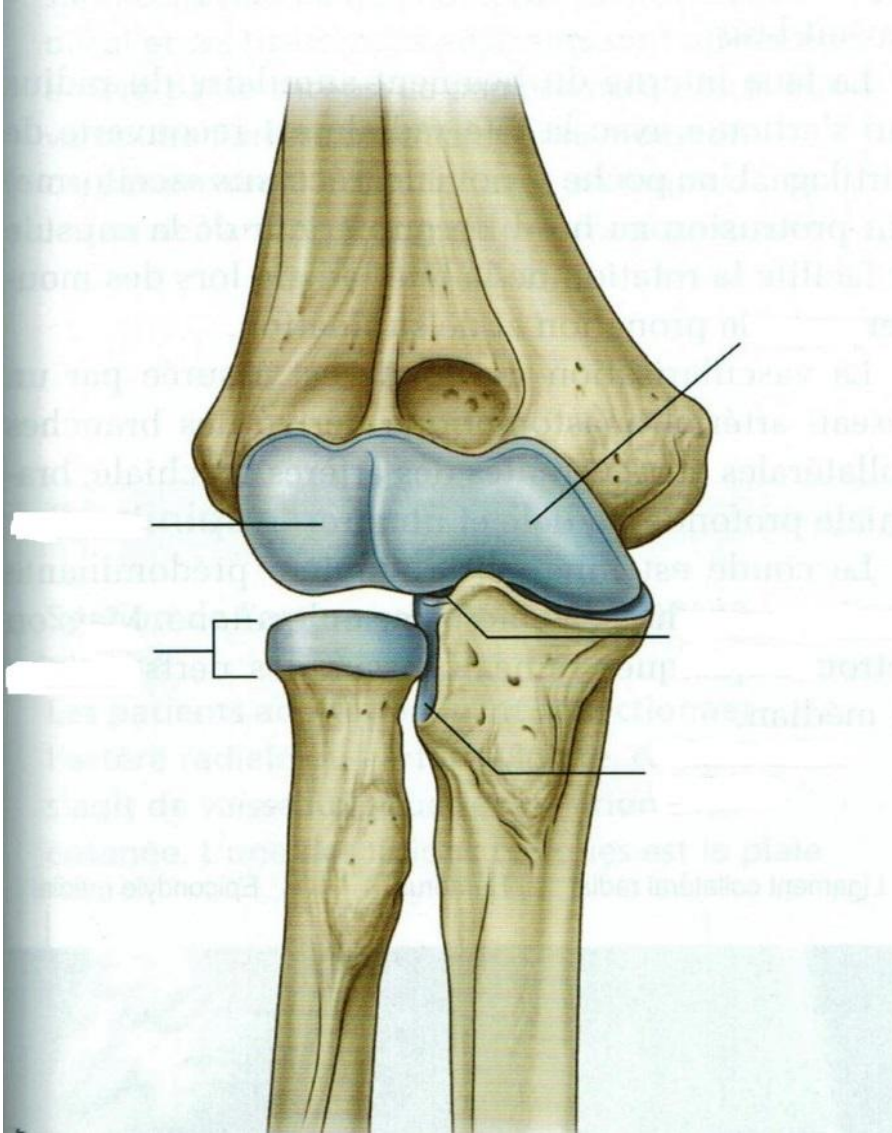

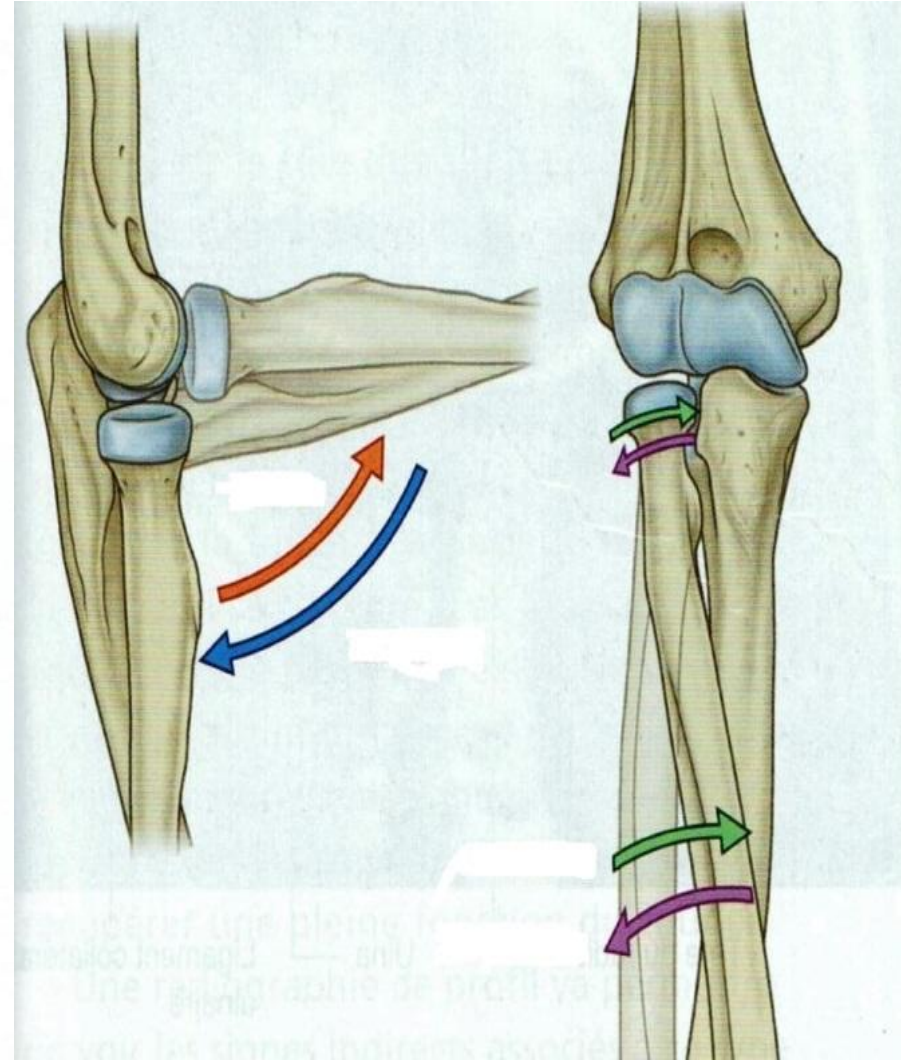

Arthrologie coude

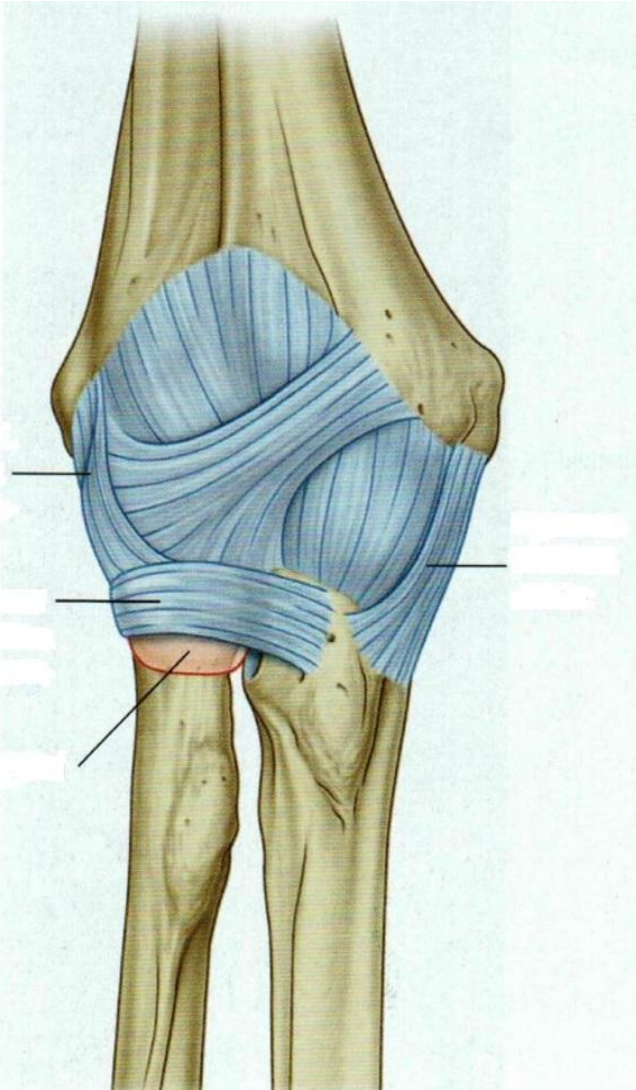

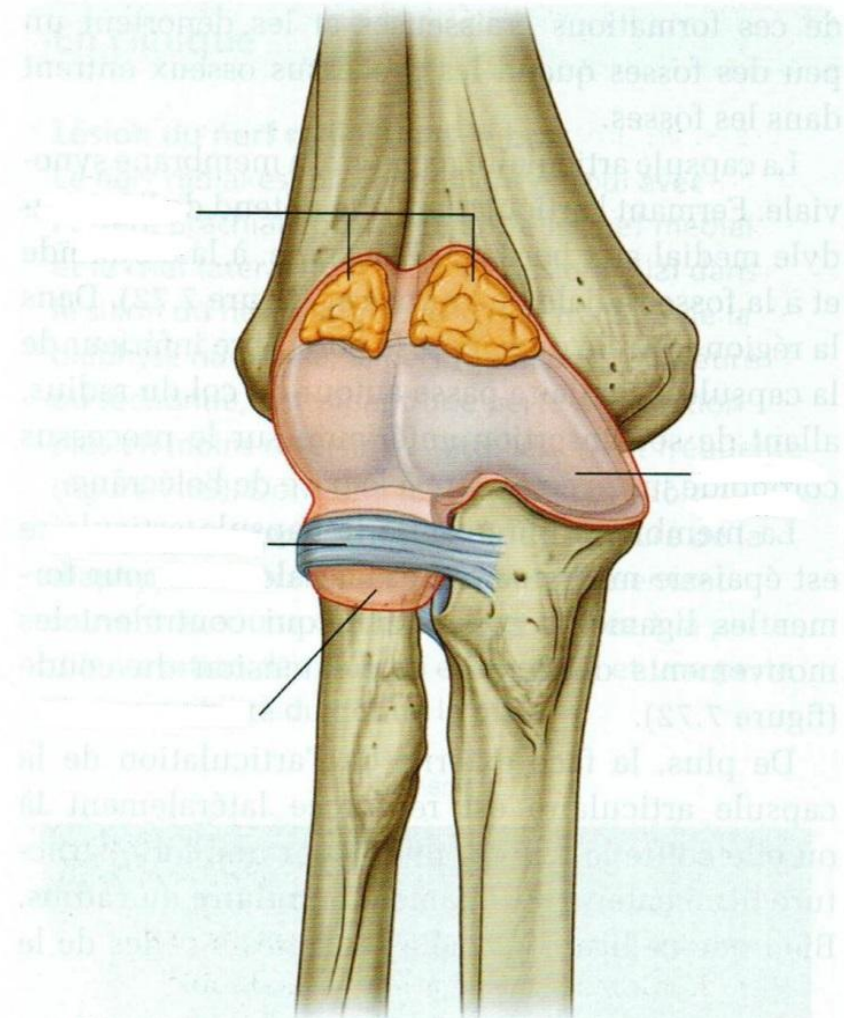

Arthrologie

vue antérieure



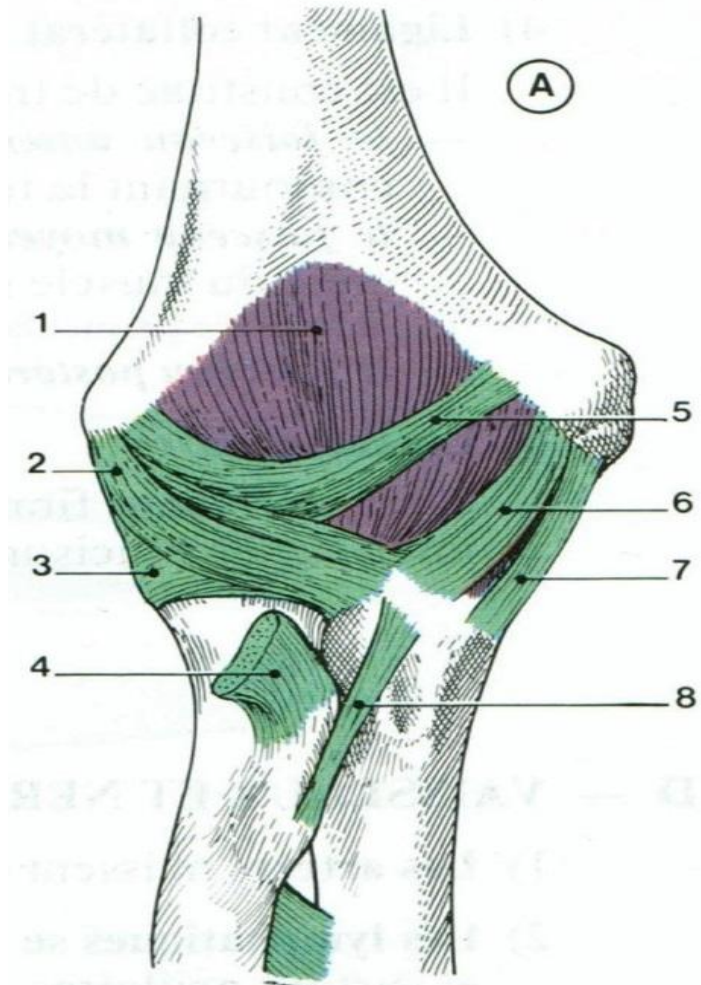

vue postérieure fléchie



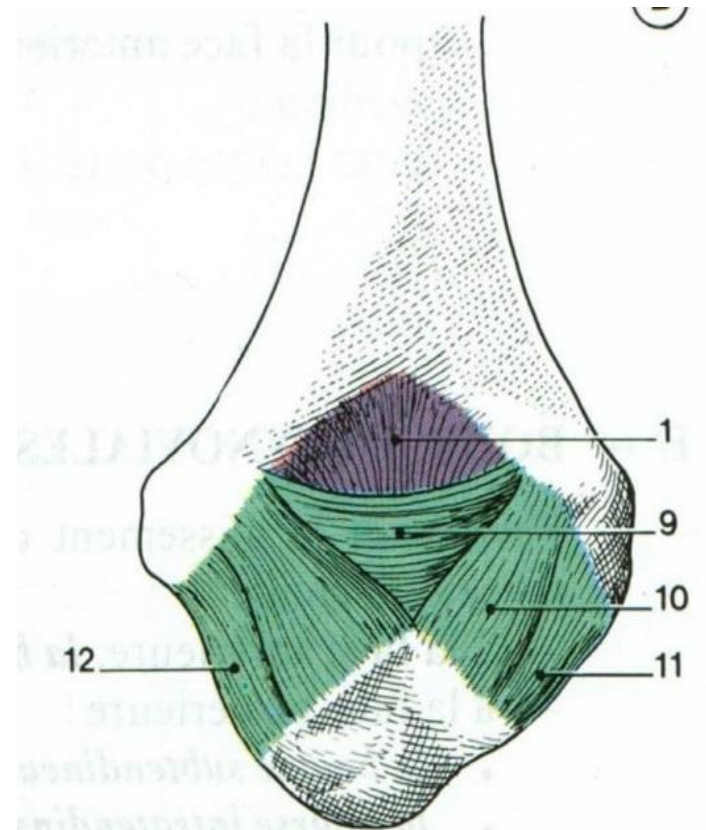

Arthrologie

vue médiale

vue latérale



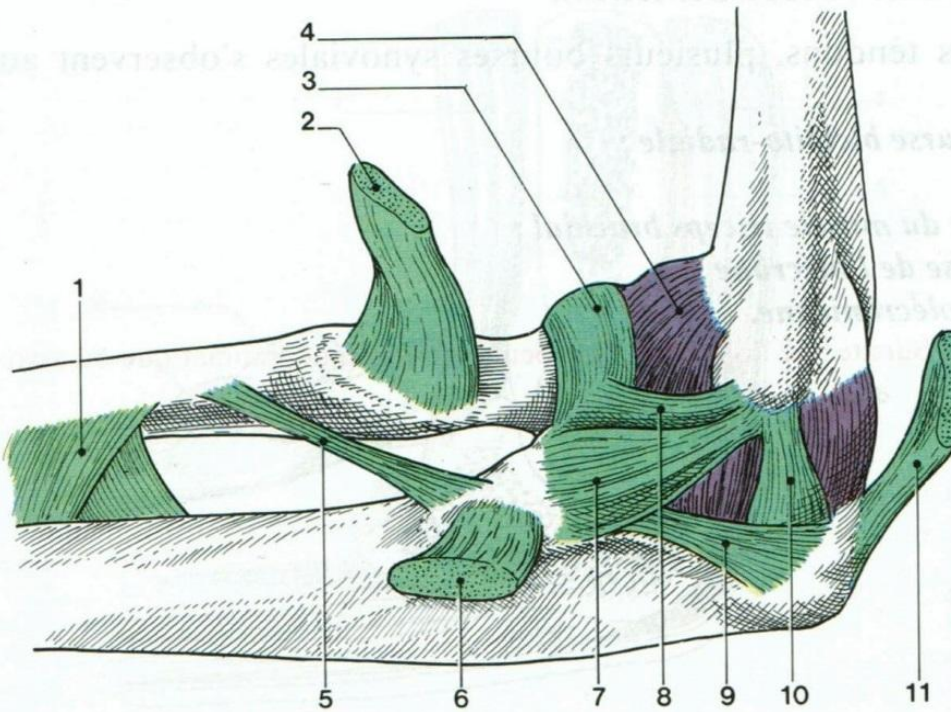

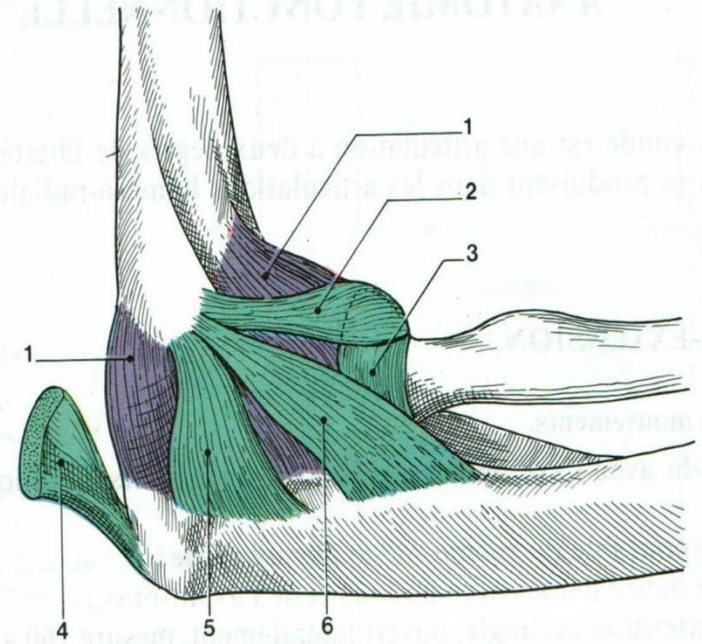

Arthrologie / radio-ulnaire sup



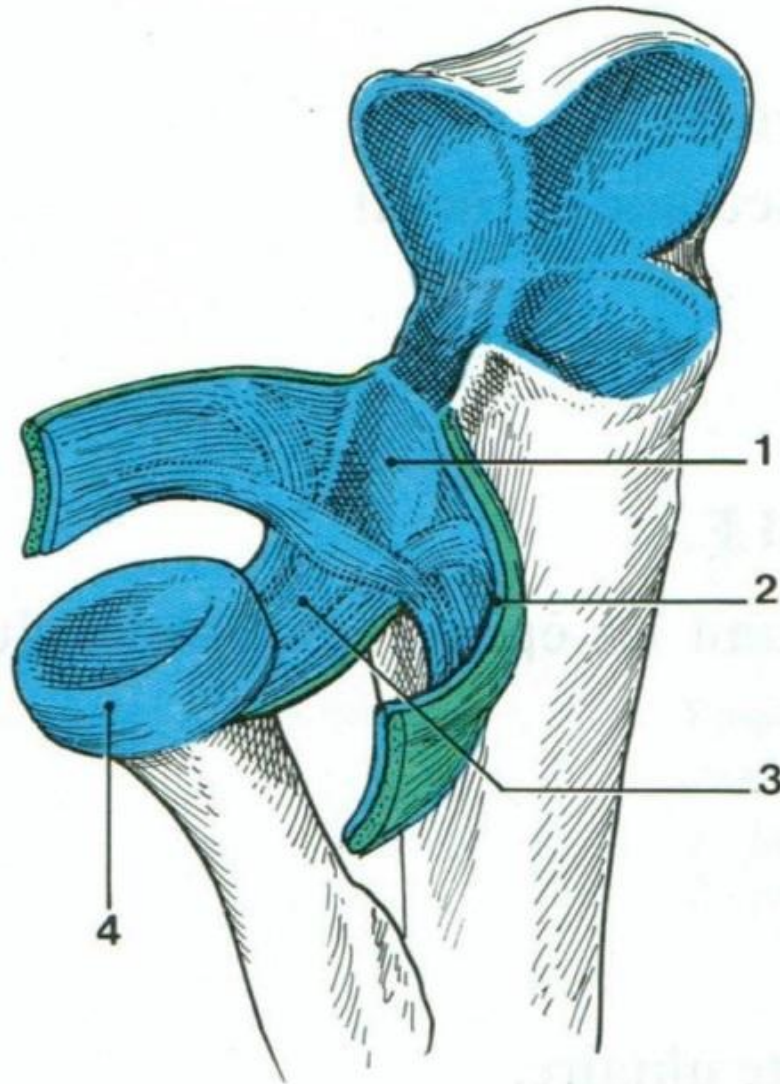

Arthrologie / avt-bras



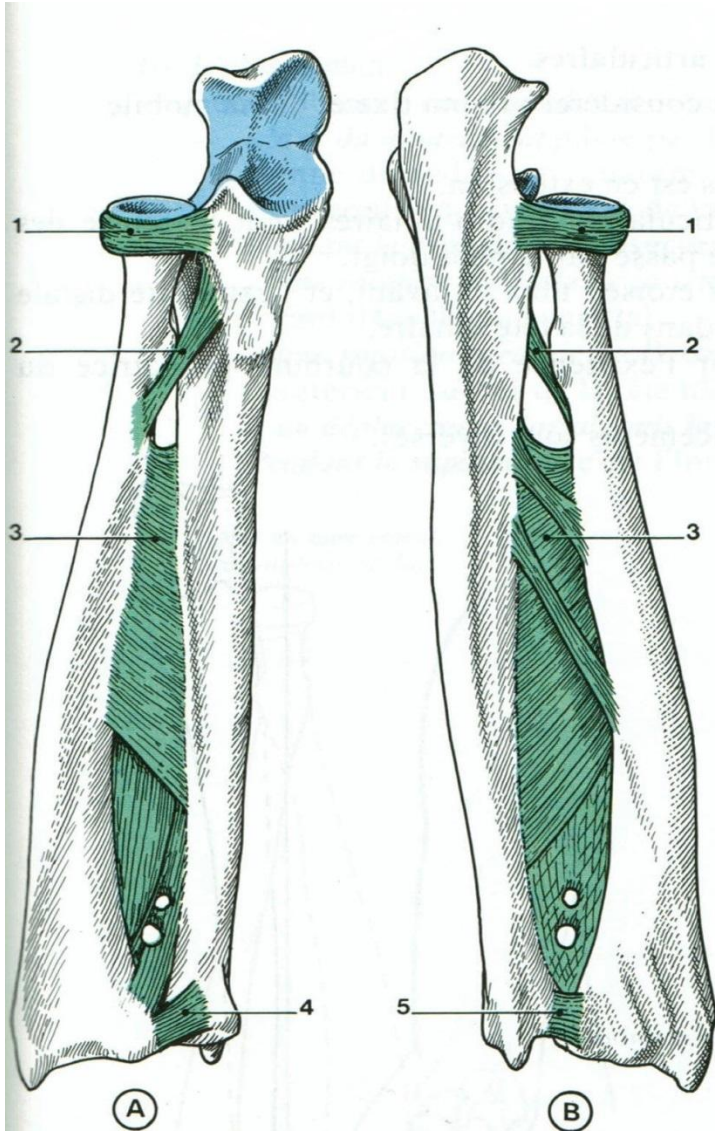

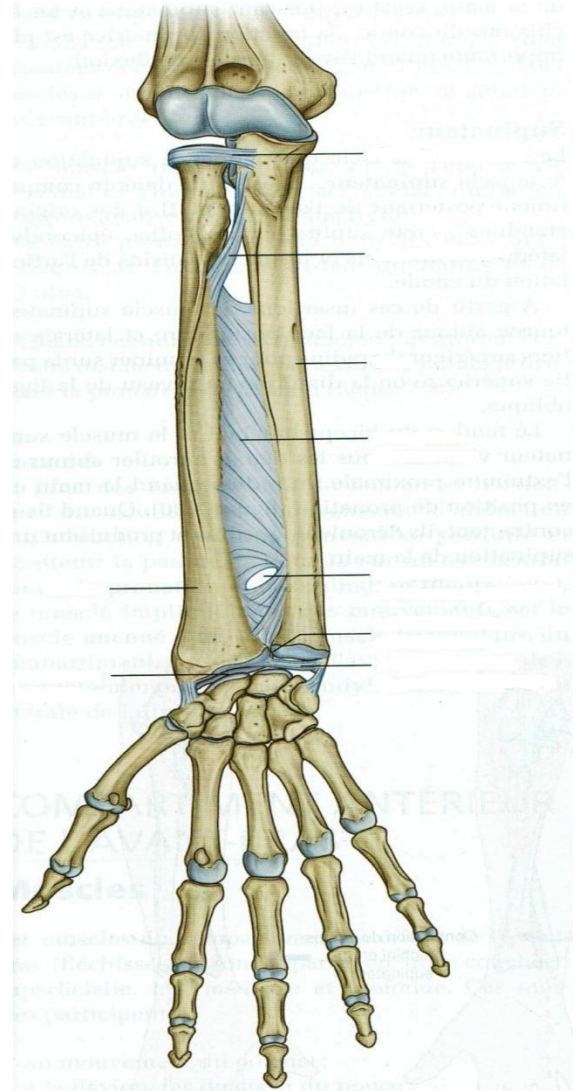

Arthrologie / prono-supination



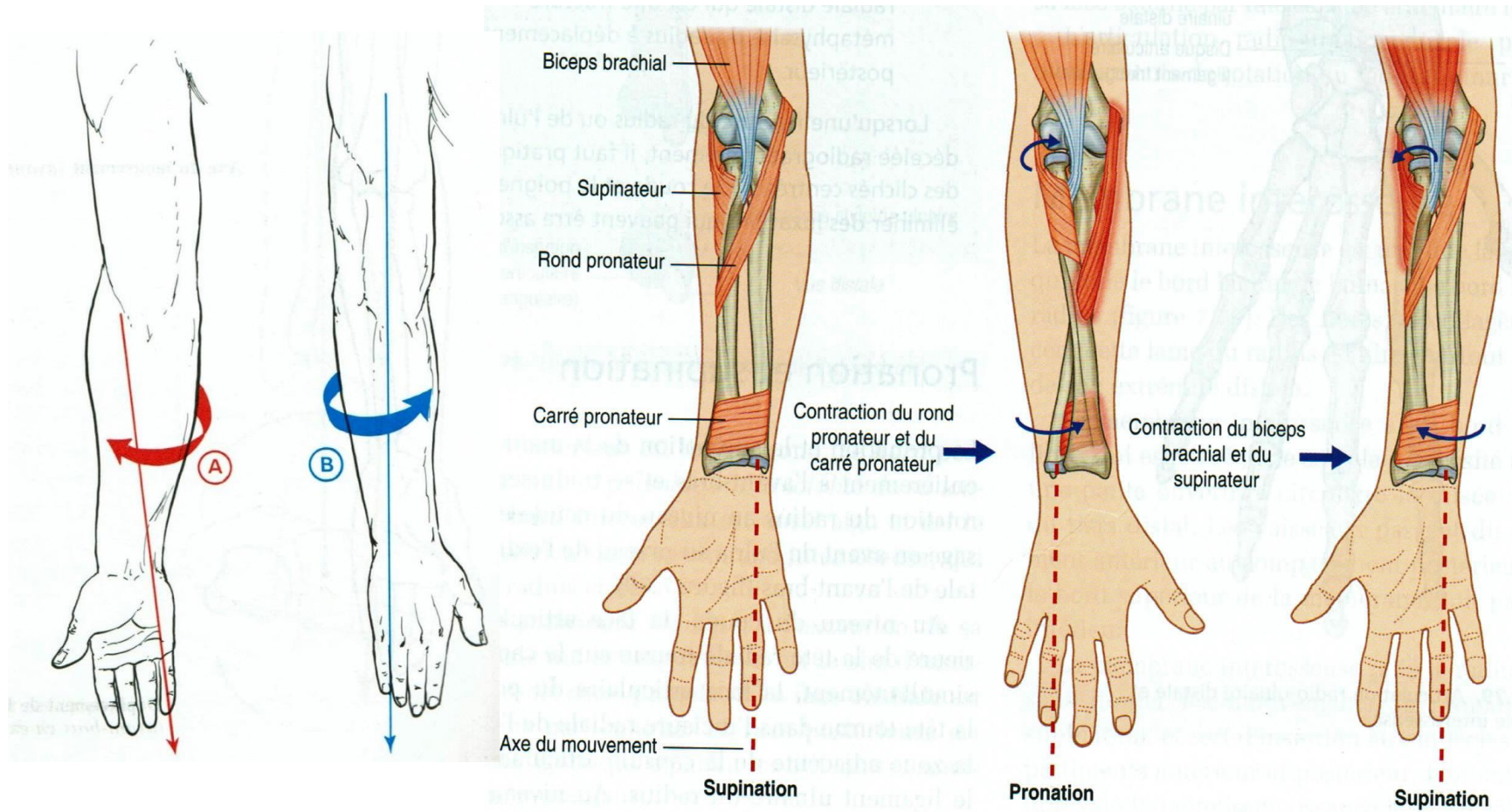

Mécanique / Prono-supination

Extension

Flexion



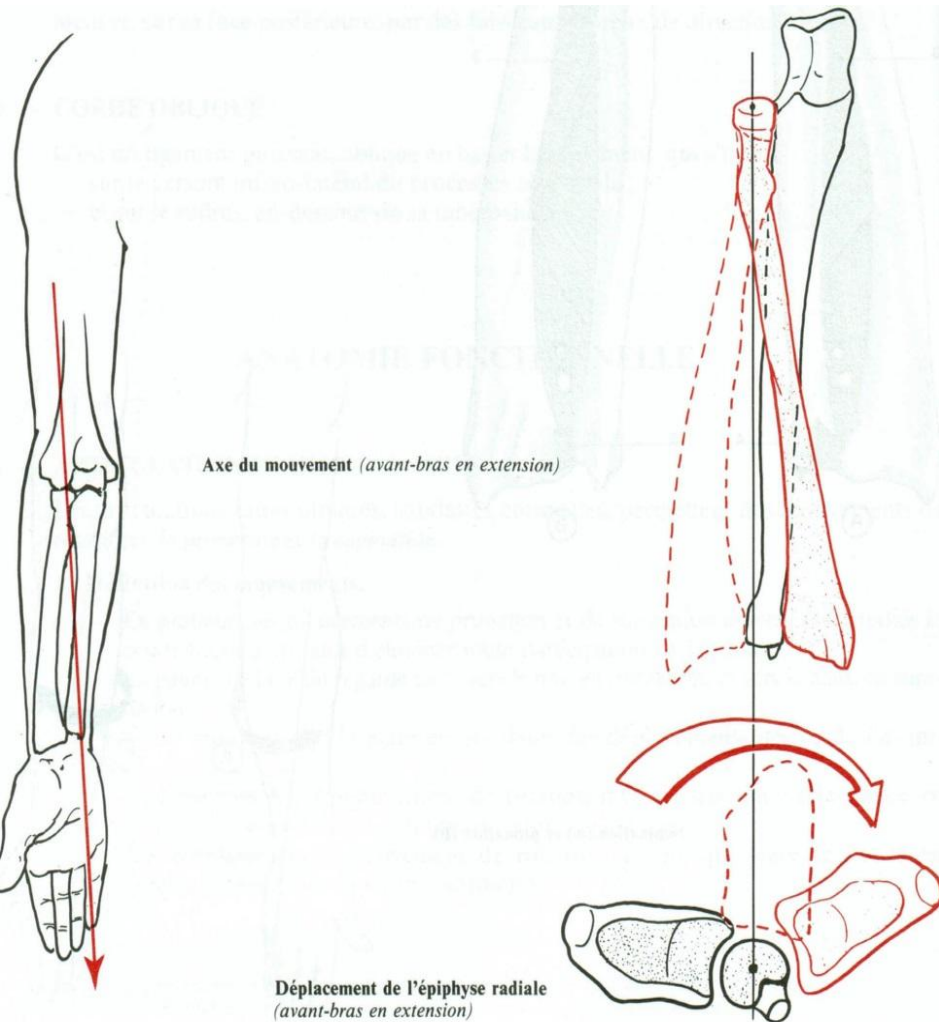

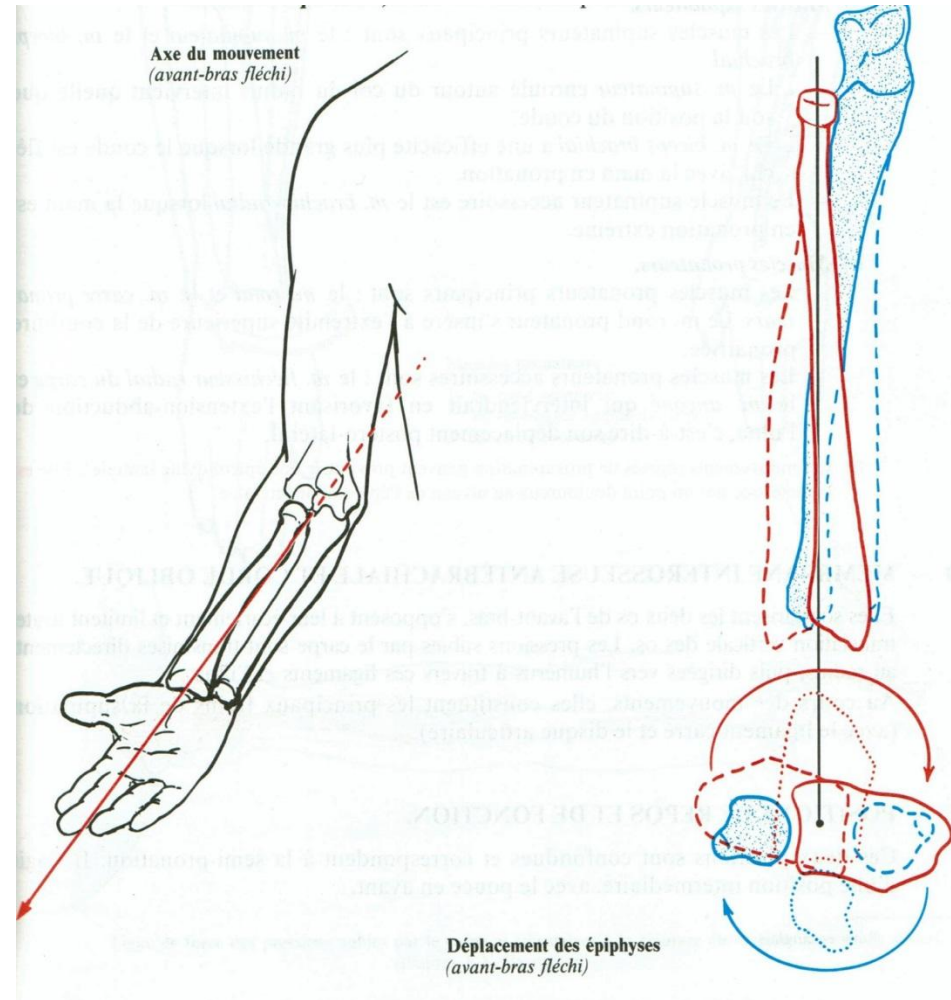

Myologie – gr.ant / plan superficiel



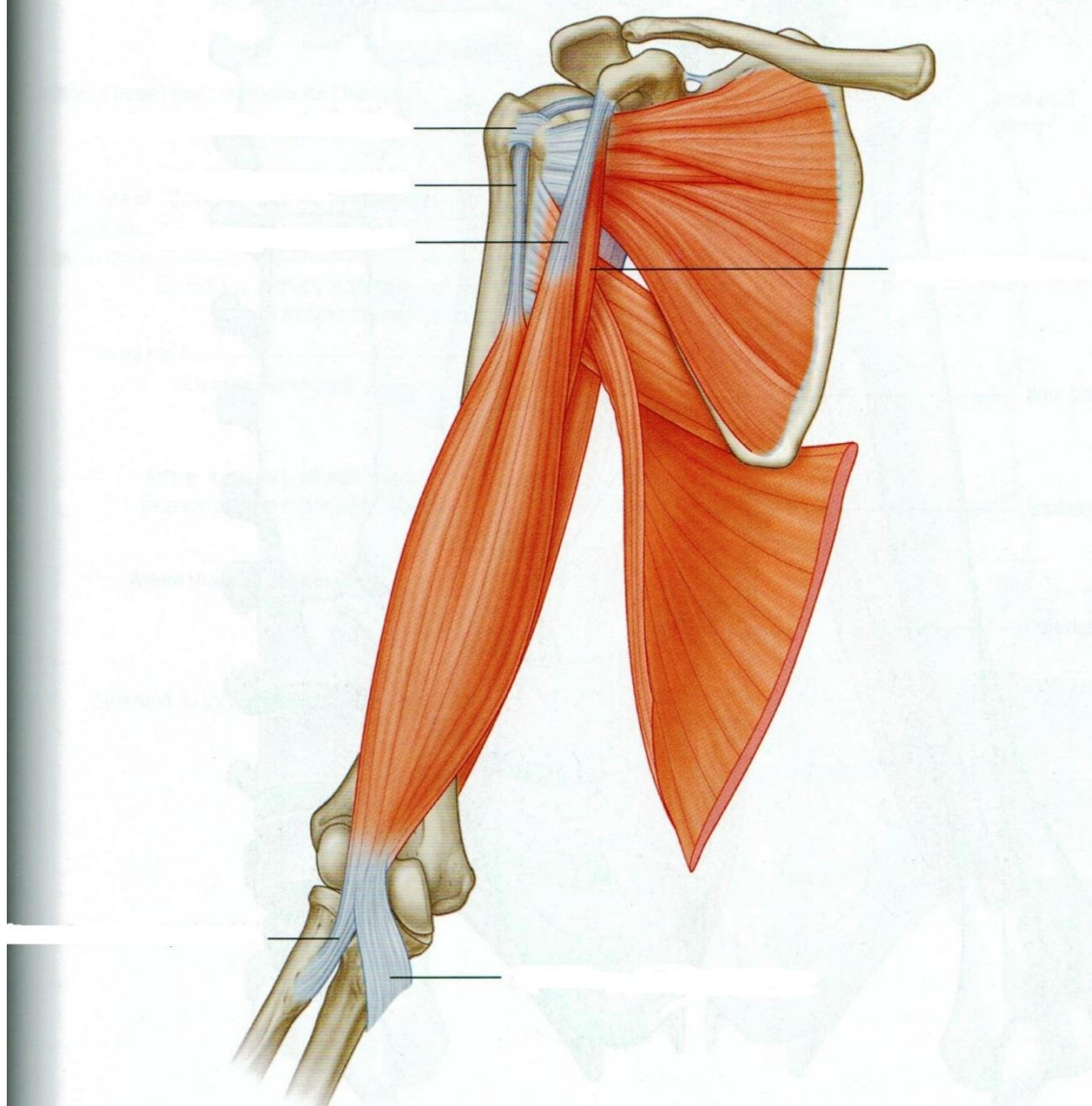

Myologie – gr.ant / plan profond



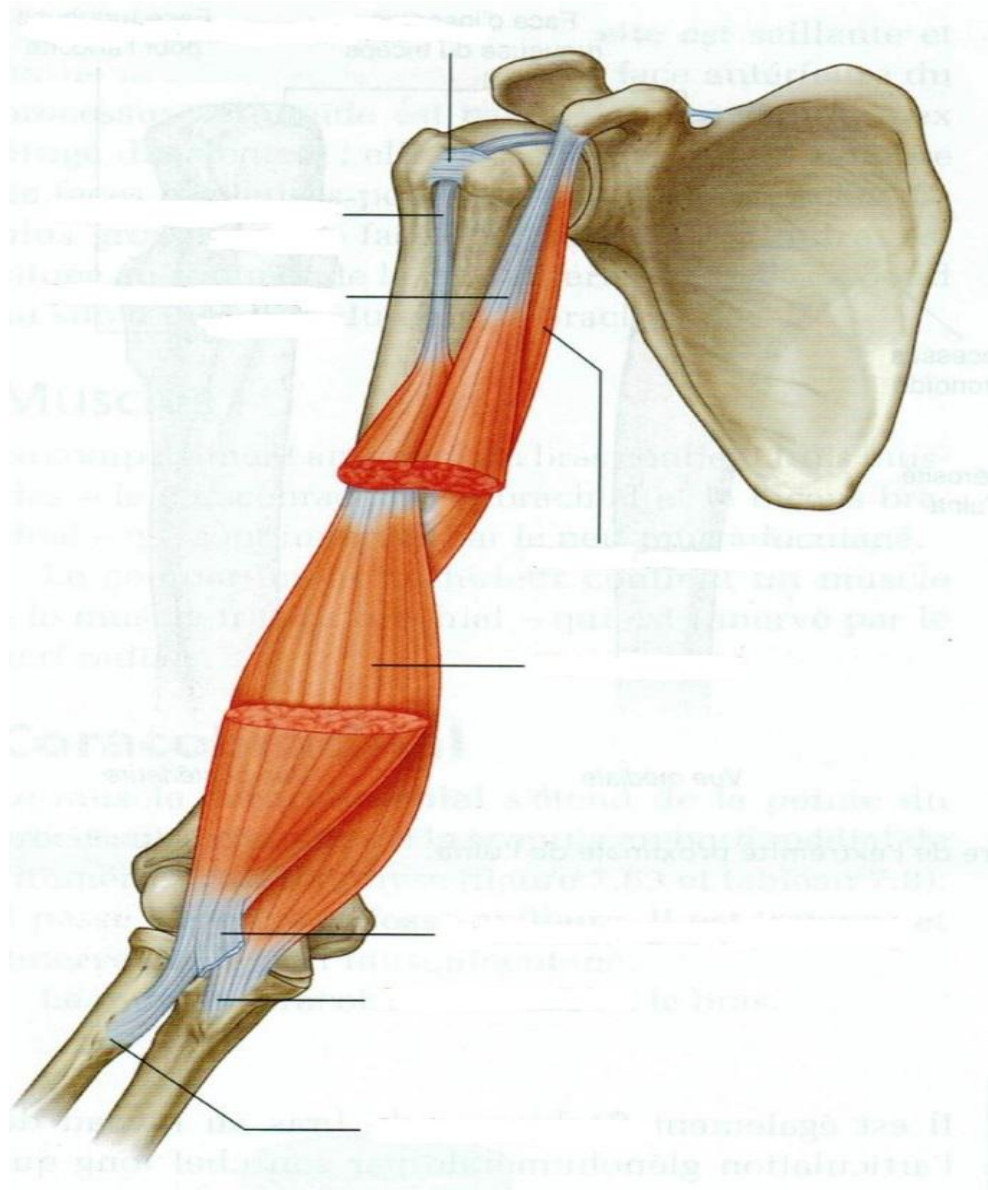

Myologie – gr.post

